

# CT of gastric antral perforation

Extra-luminal gas on Axial CT with percutaneous drain in situ

Perforation



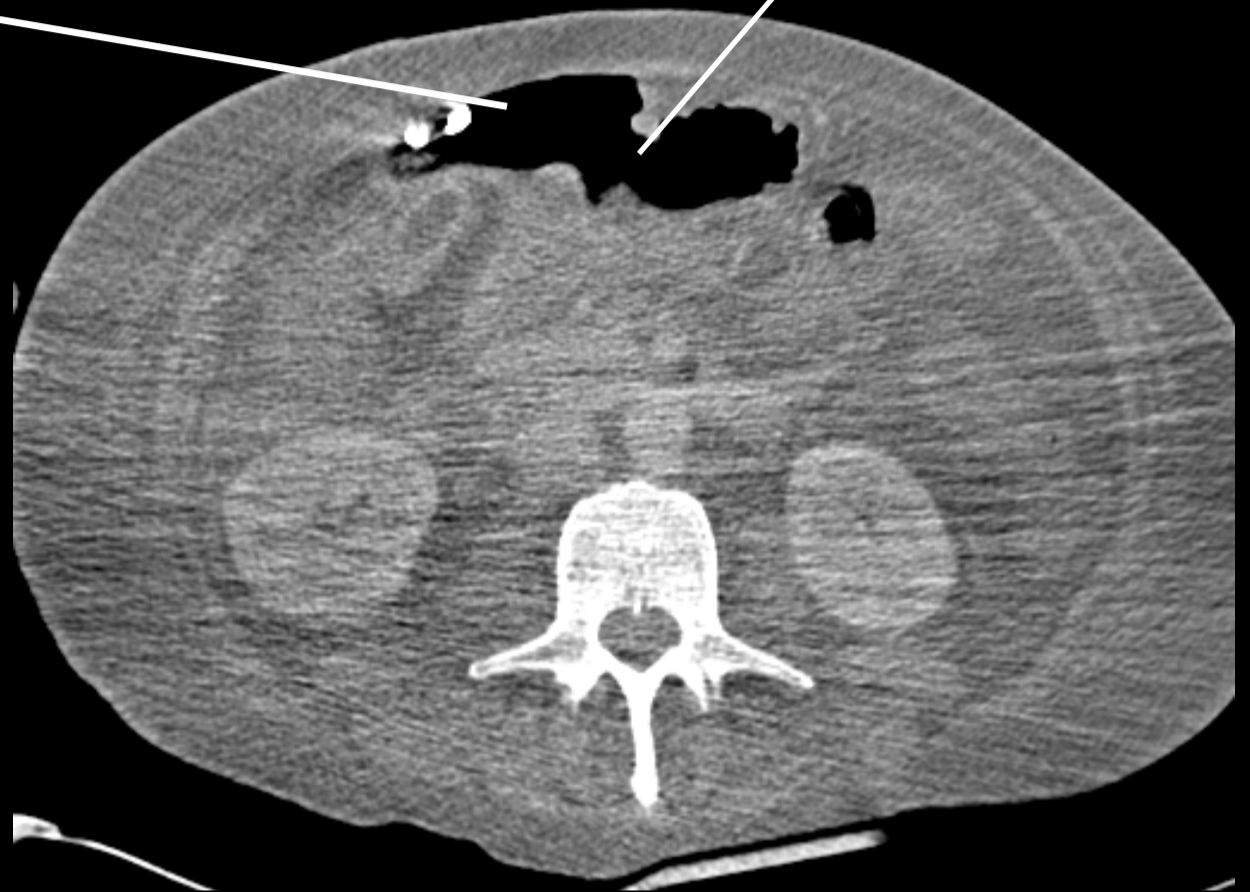

Coronal image demonstrating gas in stomach (S) and extraluminal air (E) in right upper quadrant

